

Patient Case Study

PANCREATIC CANCER PATIENT WITH COMPLETE RESPONSE

PET-CT of the pancreatic tumor after 30 days demonstrates minimal SUV uptake at lesion, potential post-treatment inflammation distal to treated lesion. PET-CT after 90 days demonstrates no PET activity and no further inflammation.



LIVER METASTASIS RESPONSE TO TREATMENT OF PANCREATIC TUMOR

90 days post treatment of the primary pancreatic tumor, a metastatic liver lesion no longer remains evident on PET-CT despite no change in systemic therapy.



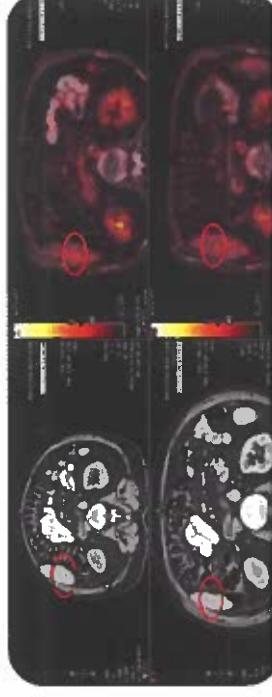

Pre treatment

90 days post
treatment